Figure 1

BEST AVAILABLE COPY

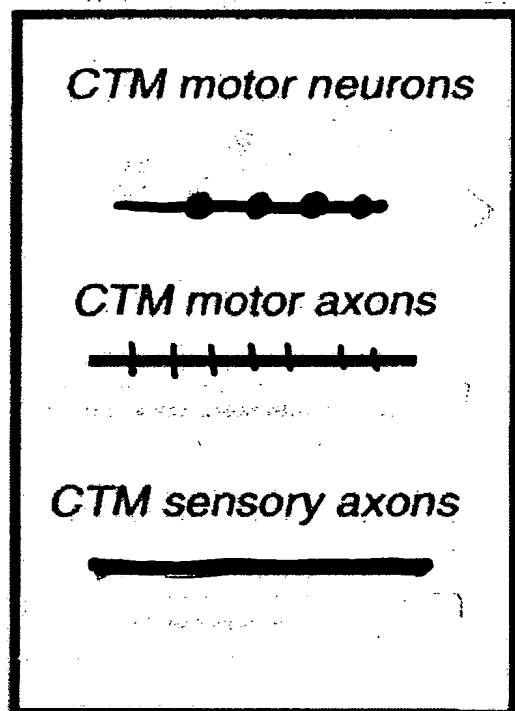

Skin Flap

A



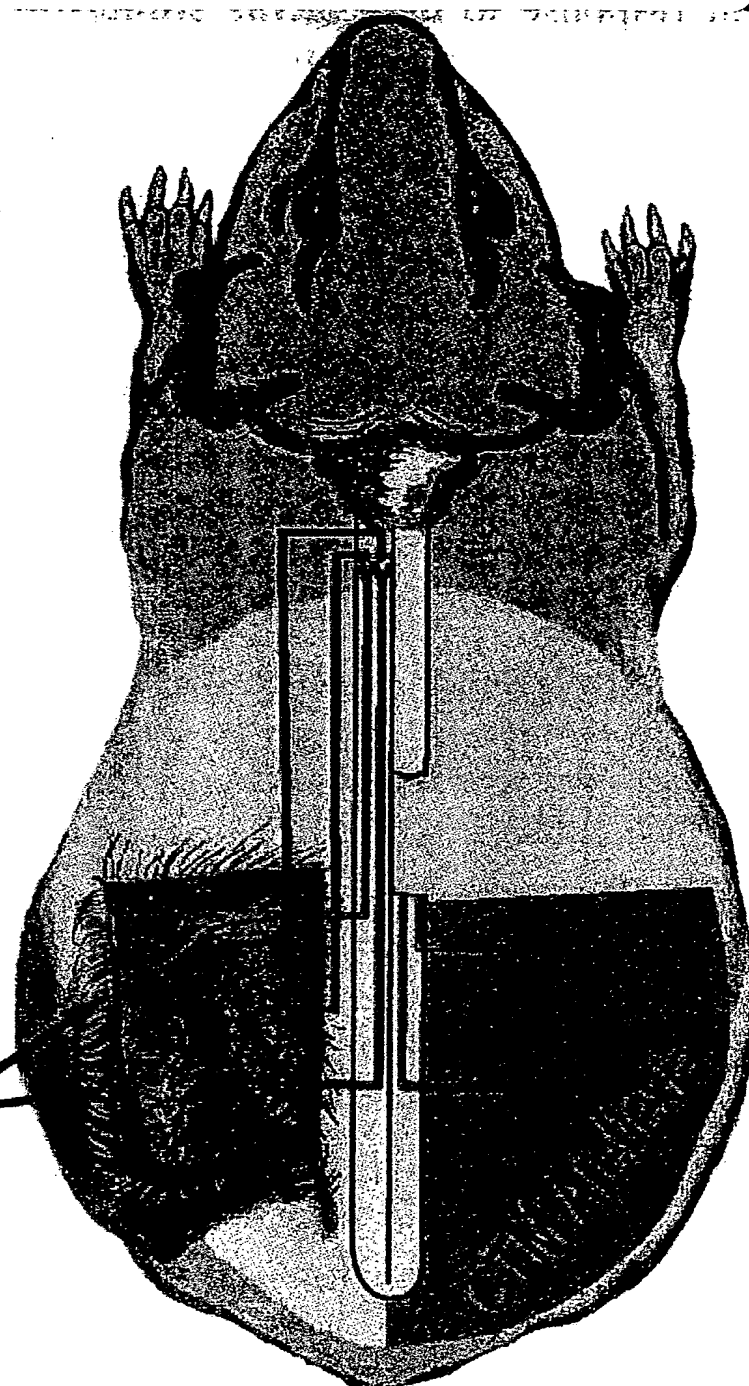

Cutaneous Trunci Muscle Reflex



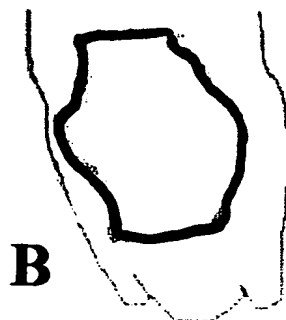

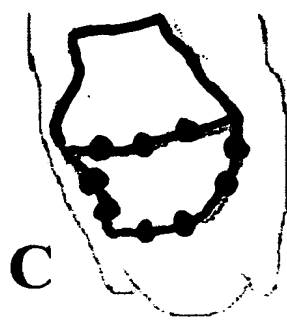

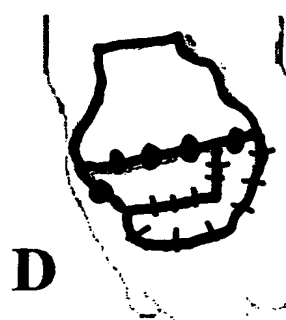

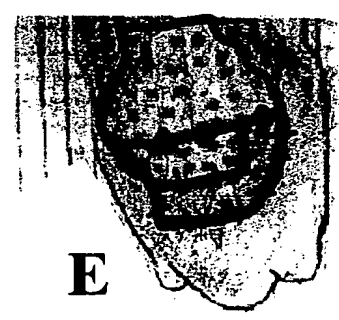

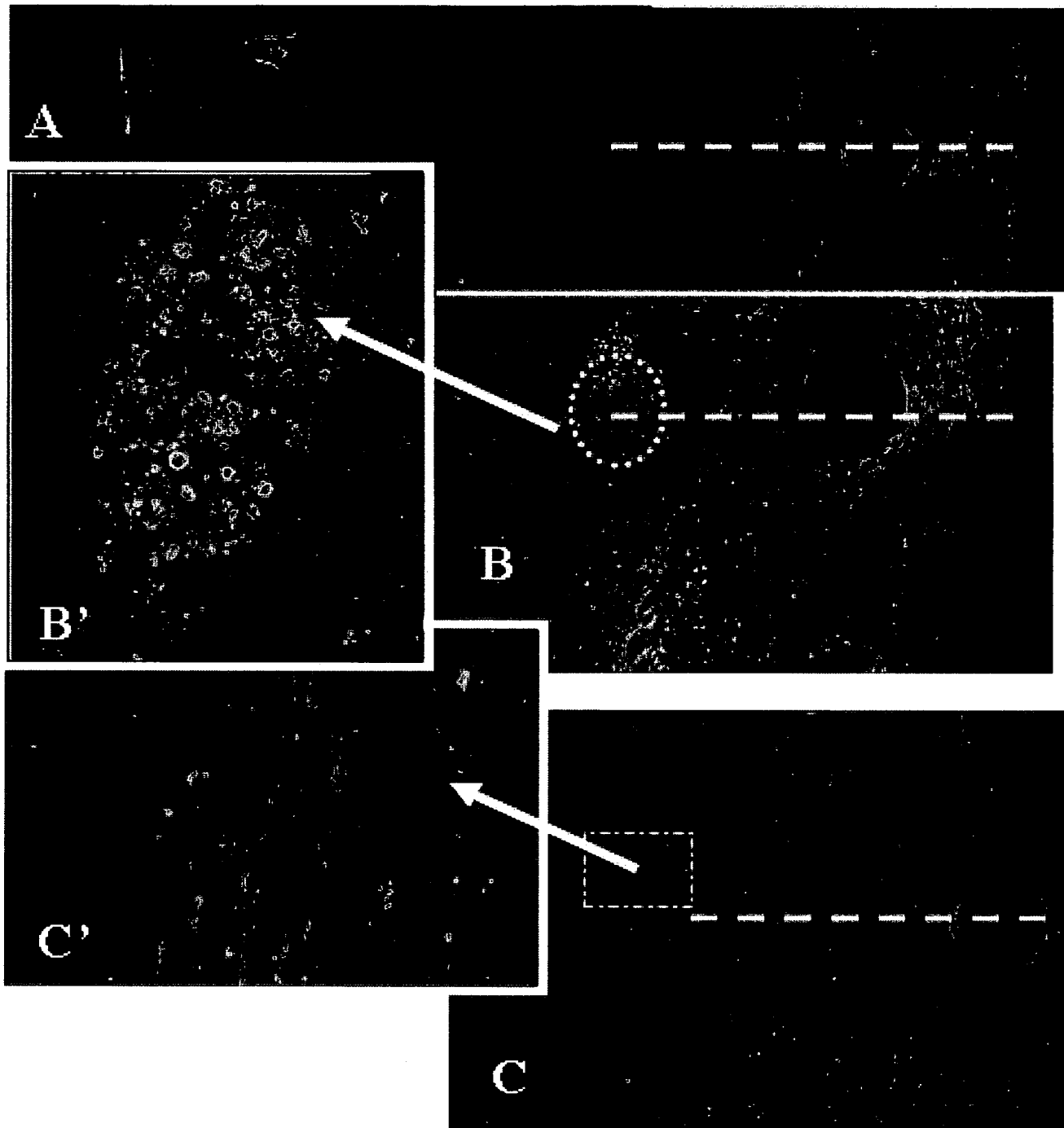

Fig 2

BEST AVAILABLE COPY

Figure 3